

Central Lancashire Online Knowledge (CLOK)

Title	Catheter-based local analgesia for the fractured mandible in a patient with a history of hereditary angioedema
Type	Article
URL	https://clock.uclan.ac.uk/28666/
DOI	https://doi.org/10.1093/jscr/rjz126
Date	2019
Citation	Hammond, Douglas, Olaore, Sunkami, Salker, Mangesh and Gallaway, Edward (2019) Catheter-based local analgesia for the fractured mandible in a patient with a history of hereditary angioedema. Journal of Surgical Case Reports, 2019 (5). rjz126.
Creators	Hammond, Douglas, Olaore, Sunkami, Salker, Mangesh and Gallaway, Edward

It is advisable to refer to the publisher's version if you intend to cite from the work.
<https://doi.org/10.1093/jscr/rjz126>

For information about Research at UCLan please go to <http://www.uclan.ac.uk/research/>

All outputs in CLOK are protected by Intellectual Property Rights law, including Copyright law. Copyright, IPR and Moral Rights for the works on this site are retained by the individual authors and/or other copyright owners. Terms and conditions for use of this material are defined in the <http://clock.uclan.ac.uk/policies/>

CASE REPORT

Catheter-based local analgesia for the fractured mandible in a patient with a history of hereditary angioedema

Douglas Hammond^{1,*}, Sunkami Olaore², Mangesh Salker³, and Edward Gallaway⁴

¹University of Central Lancashire, School of Medicine and Dentistry, Fylde Rd, Preston, PR1 2HE, ²Department of Oral and Maxillofacial Surgery, Royal Stoke Hospital, Newcastle Road, Stoke on Trent, Staffordshire, ST4 6QG, ³Department of Oral and Maxillofacial Surgery, Royal Stoke Hospital, Newcastle Road, Stoke on Trent, Staffordshire, ST4 6QG, and ⁴Department of General Surgery, Royal Blackburn Hospital, Haslingden Road, Blackburn, Lancashire, BB2 3HH

*Correspondence address. University of Central Lancashire, School of Medicine and Dentistry, Fylde Rd, Preston, PR1 2HE; Tel: +07989984293; E-mail: Dhammond1@uclan.ac.uk

Abstract

Hereditary angioedema is a rare genetic condition causing episodes of angioedema—including life-threatening laryngeal oedema. Episodes can be unpredictable, or triggered by factors such as trauma, drugs or dental treatment. When faced with a patient with a fractured mandible, who has had a severe attack of angioedema when prescribed either ibuprofen or codeine based analgesia, this required an alternative approach to analgesia. Using a catheter and local anaesthesia, we were able to keep the patient comfortable, and pain free.

INTRODUCTION

Hereditary angioedema is caused by a deficiency or malfunction of the protein C1 inhibitor (C1-INH)—also called C1 esterase inhibitor. C1-INH is part of the complement system, coagulation system and fibrinolytic system.

Symptoms include [1]:-

- Localised subcutaneous swelling:
 - o The oedema is circumscribed and non-pitting.
 - o There is no urticaria or itching.
- There may be prodromal burning, tingling, erythema or a serpiginous rash (erythema marginatum).
- Abdominal symptoms:
 - o May give a clinical picture of intestinal obstruction or an acute abdomen with tenderness and guarding.
 - o Symptoms include abdominal pain (can be severe or sudden in onset), nausea and vomiting, diarrhoea, constipation and abdominal distention.
 - o Large fluid shifts with ascites or hypovolaemic shock may occur.

Received: March 6, 2019. Accepted: April 30, 2019

Published by Oxford University Press and JSCR Publishing Ltd. All rights reserved. © The Author(s) 2019.

This is an Open Access article distributed under the terms of the Creative Commons Attribution Non-Commercial License (<http://creativecommons.org/licenses/by-nc/4.0/>), which permits non-commercial re-use, distribution, and reproduction in any medium, provided the original work is properly cited. For commercial re-use, please contact journals.permissions@oup.com



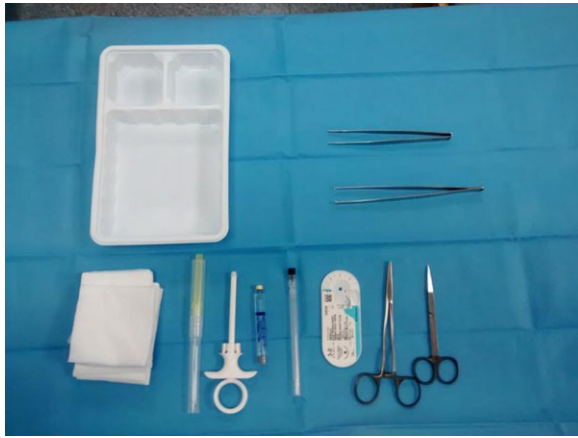

Figure 1: Equipment required for procedure.

Treatment and management is with preventative medication such as Danazol, and acute flares are treated with C1-INH.

CASE REPORT

A 24-year-old male presented with an isolated fracture of the left angle of the mandible after an alleged assault. He reported that previously both Ibuprofen and Codeine based analgesia had led to severe exacerbations of Hereditary Angioedema, each requiring intubation and ventilation to prevent loss of the airway.

He was initially prescribed Paracetamol, which was unable to control his level of pain. The patient was listed for an open reduction and internal fixation of the mandible. There was a delay to theatre for the patient, while another patient had a prolonged procedure with a life-threatening emergency.

We decide to use a catheter for analgesia delivery to the Inferior Alveolar Nerve, as this could remain in situ for the whole perioperative period, and prevent the patient having repeated injections. The patient was much more comfortable and found the method of analgesia acceptable.

There was no exacerbation of his hereditary angioedema, and his course of treatment was unremarkable after he was covered by both Danazol and C1-INH under the guidance of his regular physician.

TECHNIQUE

The technique has been developed using single use items one would typically find in an accident and emergency or ward setting.

Figure 1 demonstrates a pre-operative set of items required for placement- disposable needle and syringe, local anaesthetic, 22 Gauge spinal needle, 3-0 silk suture, needle holders and suture scissors.

Local anaesthetic is applied to the buccal mucosa to enable sutures to be placed to secure the cannula.

The catheter is placed in the same manner as an ID block, between the coronoid notch and the pterygomandibular raphe.

The needle is removed post insertion and disposed of correctly, and the catheter remains in situ.

DISCUSSION

Inferior alveolar blocks can be used for pain relief with mandibular fractures [2]. It helps to negate the need for the use of opioid based medication. This technique uses a spinal needle as a



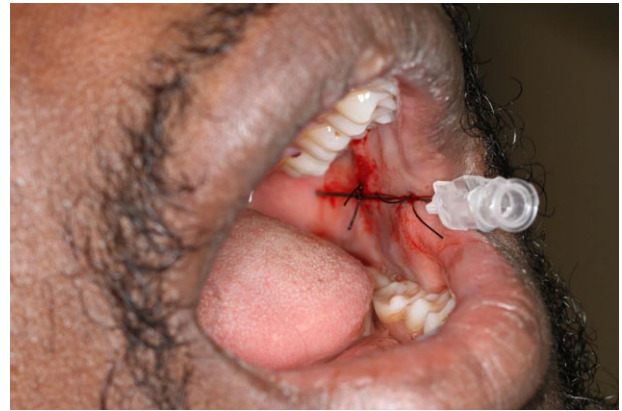

Figure 2: Picture showing two sutures are placed to secure the catheter intra-orally. The cannula is reviewed to ensure it doesn't come into contact with the dentition.



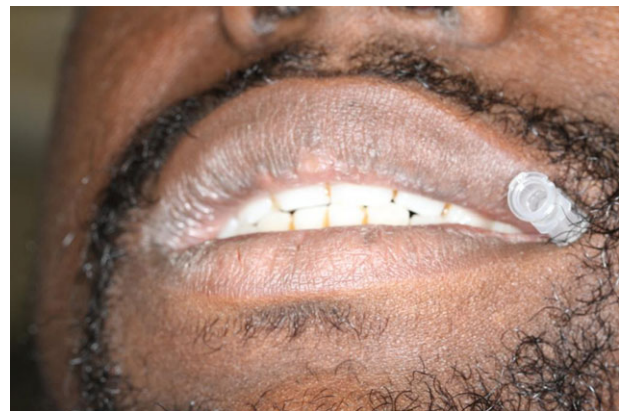

Figure 3: Picture showing the catheter portal accessibility for regular delivery of plain bupivacaine.

catheter. The catheter is inserted to enable the repeated delivery of long acting local anaesthetic such as bupivacaine to the Inferior dental nerve. The catheter, allows re-administration of analgesia in a quick, effective and non-invasive manner.

Patients awaiting definitive treatment for a fractured mandible often requires a prolonged period of being nil by mouth. This is because trauma occurs most frequently on the weekends [3], and this is when there is the most limited availability of theatre services [4]. The use of ID blocks and regional anaesthesia are well known to produce effective relief for mandibular fractures but do require a suitably trained person to deliver them, and repeated injection is not well tolerated by patients [5].

In addition the above factors many of the patients who suffer mandibular fractures tend to be under the influence of drink and/or drugs. This often means that producing a safe and clear medical and drug history can be difficult. Combined with this the risk of interactions of opioids with alcohol or illicit drugs [6], this technique allows safe and effective delivery of analgesia to the patient (Fig. 2).

To the best of the authors knowledge there have no reported cases of an intra-oral approach to produce pre or post-operative analgesia. The method could also be used with adapted techniques for patients with trismus. It also prevents the need for an extra-oral approach which may cause scarring and skin infection. The use of bupivacaine is well documented as an excellent method

for long term analgesia, and does not have to be administered by a doctor/dentist once the catheter is in situ (Fig. 3).

CONFLICT OF INTEREST STATEMENT

None declared.

REFERENCES

1. Farkas H. Management of upper airway edema caused by hereditary angioedema. *Allergy Asthma Clin Immunol* 2010;**28**:19.
2. Sawhney C, Agwaral P, Soni K. Post operative pain relief through intermittent mandibular nerve block. *Natl J Maxillofac Surg* 2011;**2**:80–1.
3. Fisher A, Ross C, Henderson C, Kirk S, Feroze M, Richmond D, et al. Major Trauma Care in England, National Audit Office. *Statement* 2010;**10**:8.
4. Ozdemir B, Sinha S, Kerthikesalingam A, Poloniecki J, Pearse R, Grocott M, et al. Mortality of emergency general surgical patients and associations with hospital structures and processes. *Br J Anaesthesia*. 2016;**116**:54–62.
5. Bataineh A, Alwarafi M. Patient's pain perception during mandibular molar extraction with articaine: a comparison study between infiltration and inferior alveolar nerve block. *Clin Oral Investig* 2016;**20**:2241–50.
6. Weathermon R, Crabb D Alcohol Research and Health, US Government Printing Office. 1999